THE BUZZ ON EYETUBE

MICRO-SCLERAL TUNNEL FOR PRESERFLO

Mario Sbordone, MD



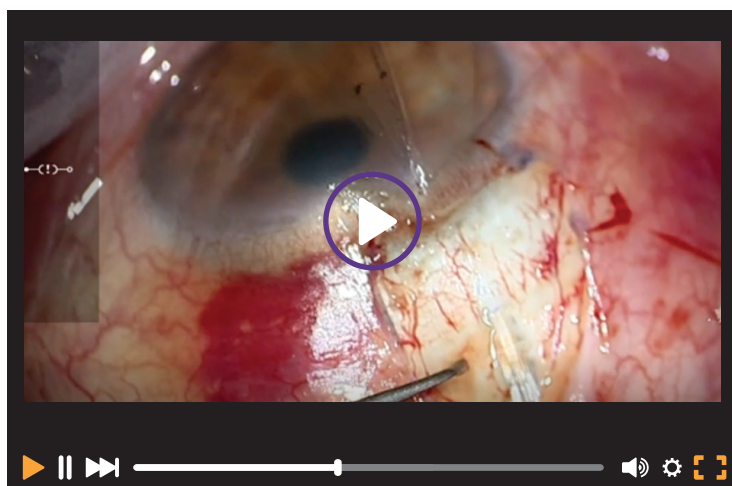

DOUBLE BELT LOOP SCLERAL FIXATION OF A SUBLUXATED IOL AND GONIOTOMY FOR PSEUDOEXFOLIATION GLAUCOMA

Edward Yung, MD



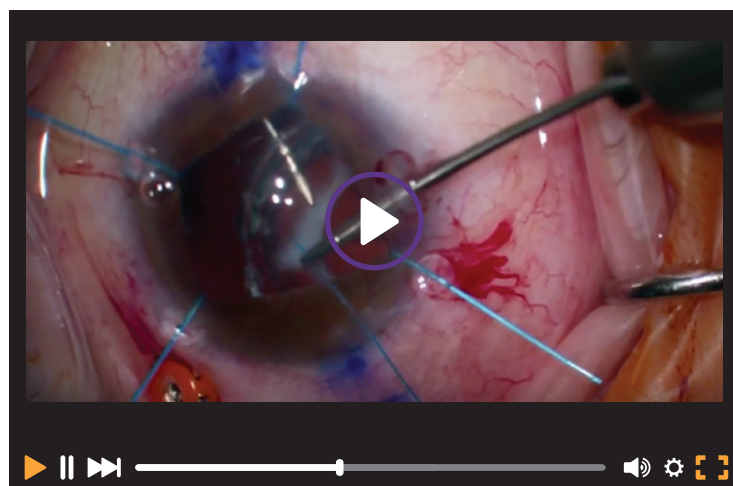

C-REX GONIOTOMY

I. Paul Singh, MD



CATARACT SURGERY WITH A PREEXISTING FILTERING BLEB

Rachel G. Simpson, MD, and Roya Garakani, DO

